VEMULA VINODKUMAR 21/03/2024 17:01:55

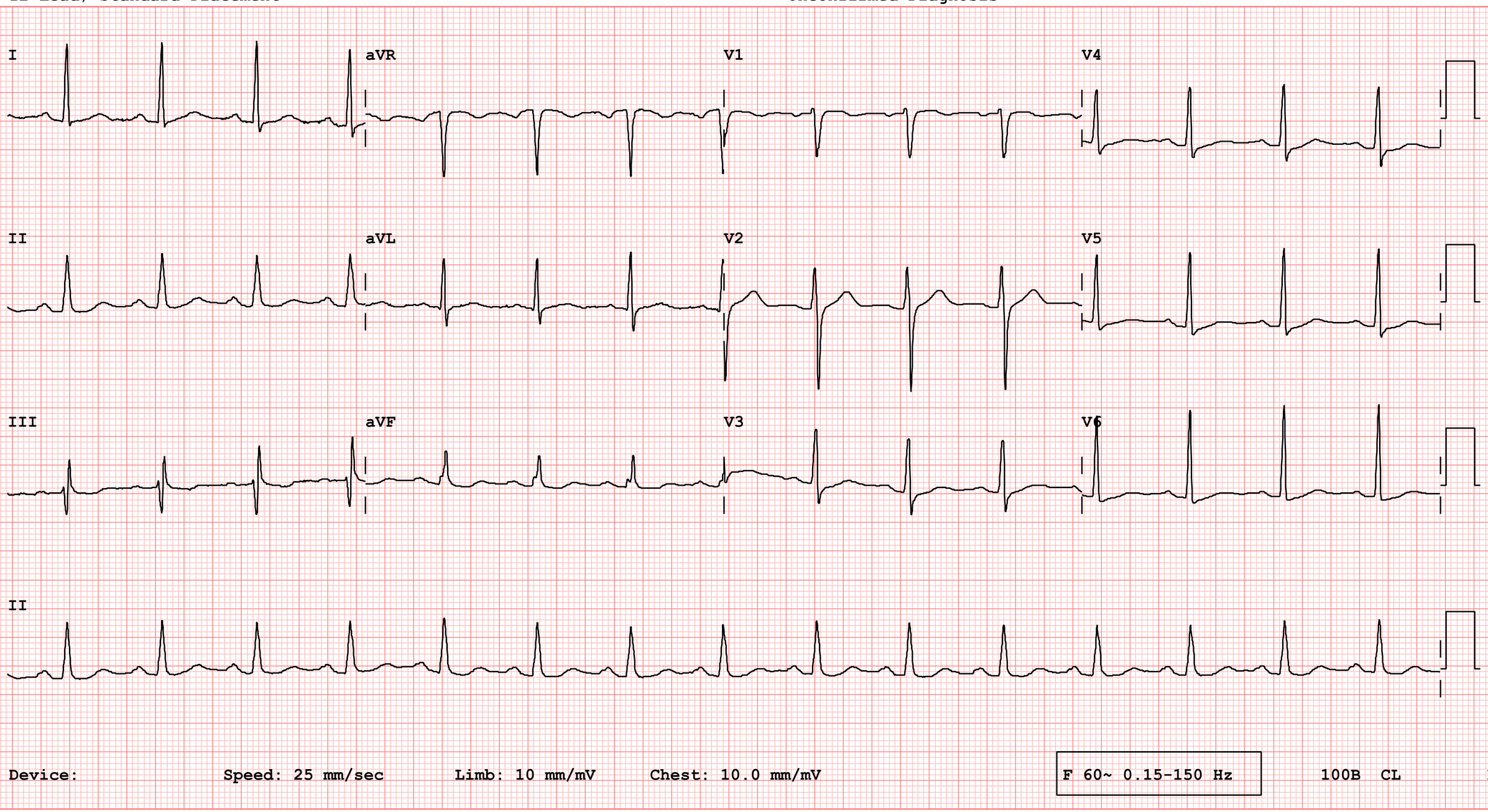
47 Years Male SRINIVASA HEART CENTRE,HNK,WGL.

Rate	91	. SINUS RHYTHM.....normal P axis, V-rate 50- 99
RR	659	. NONSPECIFIC INTRAVENTRICULAR CONDUCTION DELAY.....QRSd >115mS, not LBBB/RBBB
PR	177	. ANTERIOR INFARCT, POSSIBLY ACUTE.....ST >0.15mV, upright T, V2-V5
QRSD	122	. LATERAL LEADS ARE ALSO INVOLVED.....lat Q or ST-T abnormalities
QT	318	. BASELINE WANDER IN LEAD(S) V3,V4,V5,V6
QTcB	392	
QTcF	365	
--AXIS--		
P	35	
QRS	35	
T	15	

- ABNORMAL ECG -

>>> Acute MI <<<

12 Lead; Standard Placement Unconfirmed Diagnosis



Device: Speed: 25 mm/sec Limb: 10 mm/mV Chest: 10.0 mm/mV F 60~ 0.15-150 Hz 100B CL P?